

## ***Akabane-Virus: congenital damage in calves***



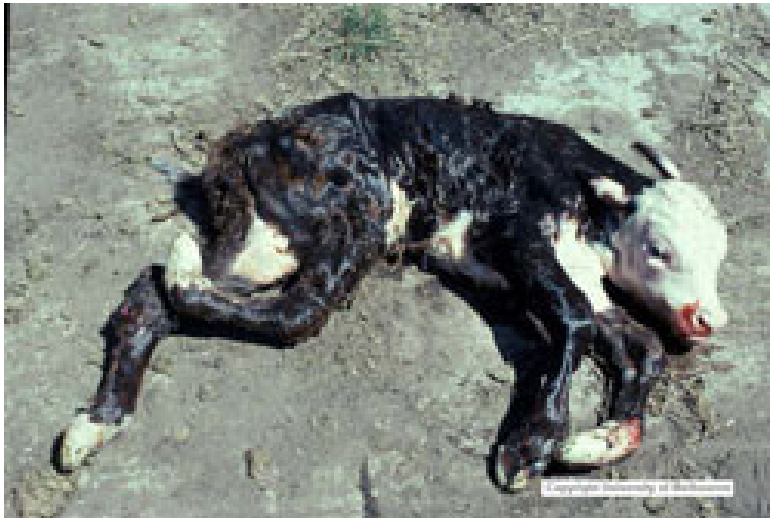

Bovine neonate. This live calf cannot stand due to severe arthrogryposis, primarily affecting the hindlimbs.

**Credit:** Dr. P. Mansell,  
University of Melbourne

**Photo ID:** AKA\_001



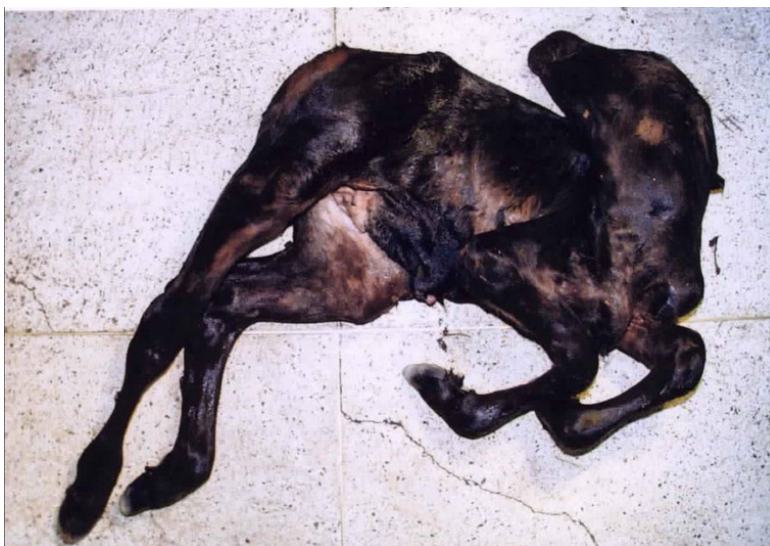

Bovine neonate (Aino). This stillborn calf exhibits torticollis and arthrogryposis.

**Credit:** Dr. K. Kawashima,  
National Institute of Animal Health,  
Japan

**Photo ID:** AKA\_002